Phantom limb pain: a case of maladaptive CNS plasticity?

Herta Flor*, Lone Nikolajsen[‡] and Troels Staehelin Jensen[§]

Abstract | Phantom pain refers to pain in a body part that has been amputated or deafferented. It has often been viewed as a type of mental disorder or has been assumed to stem from pathological alterations in the region of the amputation stump. In the past decade, evidence has accumulated that phantom pain might be a phenomenon of the CNS that is related to plastic changes at several levels of the neuraxis and especially the cortex. Here, we discuss the evidence for putative pathophysiological mechanisms with an emphasis on central, and in particular cortical, changes. We cite both animal and human studies and derive suggestions for innovative interventions aimed at alleviating phantom pain.

The amputation or deafferentation of a limb or another body part is usually followed by a global feeling that the missing limb is still present (phantom limb awareness), as well as specific sensory and kinaesthetic sensations (phantom sensations)¹. These non-painful phantom phenomena are reported by almost all amputees². Phantom limb pain, or phantom pain, belongs to a group of neuropathic pain syndromes that is characterized by pain in the amputated limb or pain that follows partial or complete deafferentation. Phantom pains have also been observed as a consequence of the loss of other body parts such as the breast³, and can occur following spinal cord injury4,5. Residual limb (or stump) pain and non-painful residual limb phenomena are sensations in the still-present body part adjacent to the amputation or deafferentation line.

Phantom pain has many features: at one end of the spectrum it is limited to simple, short-lasting and rarely occurring painful shocks in a missing body part; at the other end of the spectrum it can be a constant, excruciatingly painful experience during which the individual has a vivid and intense perception of the missing body part. It seems to be more severe in the distal portions of the phantom and can have a number of characteristics such as stabbing, throbbing, burning or cramping⁶. Its onset can be immediate, but it may also appear for the first time many years after the amputation².

Several factors can affect the occurrence and extent of phantom pain. Pre- and postoperative pain can influence subsequent phantom limb pain, and it can be difficult to differentiate postoperative, residual limb and phantom limb pain, especially in the early post-amputation phase. Perioperative pain management has improved during the past two decades and now includes both peripheral and central analgesia, but this change in treatment strategy has not resulted in a corresponding reduction of phantom pain²; phantom limb pain still occurs in 50-80% of amputees irrespective of whether the amputation is traumatic or performed for medical reasons, and therefore remains a significant problem^{7,8}. In Western countries, the main reason for amputation is chronic vascular disease. The patients are elderly and have often suffered from long-lasting pre-amputation pain. In other parts of the world, civil wars and landmine explosions result in many unfortunate cases of traumatic amputations in otherwise healthy people9. It is possible that the occurrence and nature of phantom limb pain might differ depending on whether amputation was carried out for chronic or traumatic reasons, although so far there are insufficient data to draw firm conclusions about this7. Interestingly, phantom limb pain is more frequent when the amputation occurs in adulthood, less frequent in child amputees and virtually non-existent in congenital amputees^{10,11}. Phantom limb pain could be related to a certain position or movement of the phantom, and might be elicited or exacerbated by a range of physical factors (for example, changes in the weather or pressure on the residual limb) and psychological factors (for example, emotional stress)¹².

The long-term course of phantom limb pain is unclear. Whereas some authors report a slight decline in pain prevalence over the course of several years¹³, others have described high prevalence rates in long-term amputees⁸. As discussed below, central as well as peripheral factors have been implicated as determinants of phantom limb pain: the clinical characteristics of phantom pain and

* Department of Clinical and Cognitive Neuroscience, Universitu of Heidelbera. Central Institute of Mental Health. D-68159 Mannheim. Germany. *Department of Anesthesiology and Danish Pain Research Center. §Department of Neurology and Danish Pain Research Center, Aarhus Universitu Hospital, DK-8000 Aarhus C, Denmark. Correspondence to H F e-mail: herta.flor@zi-mannheim.de doi:10.1038/nrn1991

empirical data on central factors, including reports on the effect of brain lesions on phantoms¹⁴, suggest that it cannot be completely explained by peripheral mechanisms². Psychological factors such as anxiety or depression do not seem to be a primary cause, but they might well affect the onset, course and the severity of the pain^{6,8}. Here, we review evidence that has accumulated over the past decade showing that multiple changes along the neuraxis contribute to the experience of phantom limb pain and that cortical changes have a special role.

Peripheral changes

Amputees often report pain and sensitivity to vibration and touch in the nerve that innervated the amputated limb or in the residual limb adjacent to the amputation line. A classic feature following complete or partial nerve injury is the presence of the Tinel sign, which refers to the local or referred pain (pain in the innervation territory of the damaged nerve) that occurs in response to brief mechanical stimulation of an injured nerve. Similarly, tapping of stump neuromas can cause pain in the phantom limb and in the stump².

Following experimental injury to nerves, axotomized afferent neurons show retrograde degeneration and shrinking, primarily involving unmyelinated neurons¹⁵. As a consequence of injury, terminal swelling and regenerative sprouting of the injured axon end occurs and neuromas form in the residual limb that display spontaneous and abnormal evoked activity to mechanical and chemical stimuli¹⁶. Ectopic discharges from stump neuromas represent a source of abnormal afferent input to the spinal cord and a potential mechanism for spontaneous pain and abnormal evoked pains¹⁷. Ectopic discharge from myelinated axons seems to begin earlier and tends to be rhythmic, whereas C-fibres tend to show slow, irregular patterns18. The increased excitability of injured nerves that results in ectopic discharge seems to be due to alterations in the electrical properties of cellular membranes. These alterations involve the upregulation or novel expression, and altered trafficking, of voltage-sensitive sodium channels and decreased potassium channel expression, as well as altered transduction molecules for mechano-, heat and cold sensitivity in the neuromas^{19,20}. In addition, experimental injury causes the expression of novel receptors in the neuroma that are sensitive to cytokines, amines and so on, which might enhance nociceptive processing18. Non-functional connections between axons (ephapses) might also contribute to the spontaneous activity²¹.

Nyström and Hagbarth²² carried out a classic microneurographic study in which tapping of neuromas in two amputees was associated with increased activity in afferent C-fibres and an increased pain sensation. They also found that anaesthetic blockade of neuromas eliminated spontaneous and stimulation-induced nerve activity related to the stump, but not ongoing phantom limb pain. Moreover, phantom limb pain is often present soon after amputation, before a palpable, swollen neuroma could have formed². These findings motivated a search for other potential sources of ectopic activity in the PNS that are more proximal to the residual limb. An additional site of ectopic discharge is the dorsal root ganglion (DRG). Ectopic discharges originating in the DRG can summate with ectopic activity from neuromas in the stump. Indeed, processes such as crossexcitation can lead to the depolarization and activation of neighbouring neurons, significantly amplifying the overall ectopic barrage¹⁸. Spontaneous as well as triggered sympathetic discharge can elicit and exacerbate ectopic neuronal activity from neuromas as well as at the level of the DRG²³. This could account for the frequent exacerbation of phantom pain at times of emotional distress²⁴. Additional factors such as temperature, oxygenation level and local inflammation in neuromas and associated DRGs might also have a role.

In animal studies, nerve injury-induced sensorysympathetic coupling with sympathetic sprouting into the DRGs has been described, although the role of this phenomenon in phantom limb pain is not clear¹⁸. In some patients, the sympathetic maintenance of phantom limb pain is supported by evidence that systemic adrenergic blocking agents sometimes reduce phantom limb pain²⁵. Similarly, injections of adrenaline into stump neuromas have been shown to increase phantom limb pain and paraesthesias in some amputees²⁵. Although sympathetically maintained pain does not necessarily covary with regional sympathetic abnormalities, in some patients sympathetic dysregulation in the residual limb is apparent. For example, a microneurographic study of sympathetic fibres in skin (but not deep somatic) nerves in human lower limb amputees²⁶ showed abnormal sympathetic activity in the lower limb; however, none of these individuals suffered from phantom limb pain. It might be that deep somatic fibres could have a greater role in phantom pain, although these were not studied here. So, damaged and reorganized nerve endings together with an altered activity in the DRG represent a potential source of pain and abnormal evoked activity in nerve injury, including phantom limb pain.

Central changes: the spinal cord

Local anaesthesia of the stump or the plexus, or epidural anaesthesia, do not eliminate ongoing phantom limb pain in all amputees^{27,28}; for example, 50% of the amputees in a study involving anaesthesia of the brachial plexus²⁷ were pain-free, suggesting the involvement of more central factors. Anecdotal evidence in human amputees was the first to indicate that spinal mechanisms might have a role in phantom limb pain. For example, during spinal anaesthesia, phantom pains have been reported to occur in patients who were pain-free at the time of the procedure²⁹. Although direct evidence for spinal changes in human amputees is lacking, experimental data based on animal models of nerve injury are becoming available that point towards an important role for CNS processes in neuropathic pain.

Increased activity in peripheral nociceptors related to inflammatory pain leads to an enduring change in the synaptic responsiveness of neurons in the dorsal horn of the spinal cord, a process known as central sensitization³⁰. Central hyperexcitability similar to sensitization might also be triggered by nerve injury, as occurs

Neuroma

When a limb is severed, a terminal swelling or 'endbulb' is formed and axonal sprouting occurs. In the case of an amputation, sprouting and endbulb formation lead to a neuroma, a tangled mass that forms when the axons cannot reconnect or can only partially reconnect, as is the case in partial lesions. These neuromas generate abnormal activity that is called ectopic because it does not originate from the nerve endings.

Dorsal root ganglion

A nodule on a dorsal root that contains cell bodies of afferent spinal neurons, which convey somatosensory input to the CNS.

Paraesthesia

An abnormal skin sensation such as tingling or itching.

during amputation. For example, spinal changes associated with nerve injury include increased firing of the dorsal horn neurons, structural changes at the central endings of the primary sensory neurons and reduced spinal cord inhibitory processes³¹. Inhibitory GABA (γ -aminobutyric acid)-containing and glycinergic interneurons in the spinal cord could be destroyed by rapid ectopic discharge or other effects of axotomy³², or might change from having an inhibitory to an excitatory effect under the influence of brain-derived neurotrophic factor (BDNF) released from microglia³³, thereby contributing to a hyperexcitable spinal cord.

Another CNS process that might contribute to the hyperexcitability of spinal cord circuitry following major nerve damage is that of the downregulation of opioid receptors, on both primary afferent endings and intrinsic spinal neurons³⁴. This is expected to add to disinhibition due to the reduction of normally inhibitory GABA and glycine activity. In addition, cholecystokinin³⁵, an endogenous inhibitor of the opiate receptor, is upregulated in injured tissue, thereby exacerbating this effect of disinhibition.

Changes that might trigger abnormal firing have also been noted in ascending projection neurons from the spinal cord to supraspinal centres. These changes depend on the cascade of biological events that takes place in the spinal cord after peripheral nerve damage. Part of this sensitization is due to, for example, inflammation-induced facilitation of the response of NMDA (N-methyl-D-aspartate) receptors to the primary afferent neurotransmitter glutamate³⁶. A remarkable effect of the spinal changes evoked by nerve injury is that low-threshold afferents can become functionally connected to ascending spinal projection neurons that carry nociceptive information to supraspinal centres. Substance P is normally expressed only by C-afferents and $A\delta$ afferents, most of which are nociceptors. The injury-triggered expression of substance P by Aβ fibres could render them more like nociceptors. For example, it might permit ectopic or normal activity in AB fibres to trigger and maintain central sensitization. When this happens, normally innocuous A-fibre input from the periphery, ectopic input and input from residual intact low-threshold afferents might contribute to phantom pain sensation³⁷.

Following peripheral nerve injury, degeneration of central projection axons occurs. Massive deafferentation is observed when dorsal roots are injured, or cut off from the spinal cord. Deafferentation could act hand-in-hand with the central effects of peripheral denervation to bring about the changes that contribute to spinal hyperexcitability. A mechanism that might be of special relevance to phantom phenomena is the invasion of regions of the spinal cord that are functionally vacated by injured afferents. For example, in the neuroma model in rats and cats, there is an expansion of receptive fields on skin adjacent to the denervated part of the limb, and a shift of activity from these adjacent areas into regions of the spinal cord that previously served the part of the limb that was functionally deafferented by the nerve lesion³⁸. In amputees and patients with severed cervical nerve roots, signs of hyperexcitability can be demonstrated in dermatomes adjacent to the denervated limb part, possibly indicating the spread of spinal hyperexcitability from denervated segments to segments immediately rostral and caudal to the denervated zone (T.S.J. *et al.*, unpublished observations). Such reorganization of the spinal map of the limb, which could be due to the unmasking of previously silent connections, is also reflected in brainstem and cortical remapping (see below).

Central changes: brainstem, thalamus, cortex

A number of observations in amputees indicate that supraspinal changes could be important. For example, paraplegic individuals with high spinal cord injuries can experience pain in the lower part of the body⁴, although the relevance of this phenomenon for phantom pain after amputation is not clear. Moreover, spinal anaesthesia does not always eliminate ongoing phantom limb pain²⁸. In primates, the spinal cord forms only 2% of the CNS compared with 15% in rats³⁹, suggesting an important role for supraspinal mechanisms in plastic changes in the primate CNS. It is possible that spinal changes contribute to supraspinal changes, although the extent of the contribution is unclear. Supraspinal changes related to phantom limb pain involve the brainstem, thalamus and cerebral cortex. For example, there is evidence that axonal sprouting in the cortex is involved in the reorganizational changes observed in amputated monkeys⁴⁰. Thalamic stimulation and recordings in human amputees have revealed that reorganizational changes might also occur at the thalamic level and are closely related to the perception of phantom limbs and phantom limb pain⁴¹. Studies in monkeys have shown that changes in the cortex might be relayed from the brainstem and thalamus⁴²⁻⁴⁵; however, alterations at the subcortical level could also originate in the cortex, which has strong efferent connections to the thalamus and lower structures^{46,47}. FIGURE 1 summarizes the putative contributions of peripheral, spinal and supraspinal processes in phantom limb pain.

Cortical reorganization. New insights into phantom limb pain have come from studies demonstrating changes in the functional and structural architecture of the primary somatosensory (SI) cortex subsequent to amputation and deafferentation in adult monkeys. In these studies, the amputation of digits in an adult owl monkey led to an invasion of adjacent areas into the representation zone of the deafferented fingers48, as revealed by microelectrode recordings. Pons et al.49 reported an even greater cortical reorganization following deafferentiation of the dorsal root (dorsal rhizotomy), with the representation of the cheek in the SI cortex taking over the cortical arm and hand representation in the range of centimetres. On the basis of these findings, Ramachandran et al.⁵⁰ suggested that referred sensations in the phantom (that is, painful and non-painful phantom sensations that can be elicited by stimulating body areas adjacent to but also far removed from the amputated limb) are a perceptual correlate of reorganizational processes in

Microglia

Glial cells are the 'glue' of the nervous system, and support and protect the neurons. Microglia are a special form of small glial cells; they have immune functions and can be involved in inflammatory actions.

Substance P

A neuropeptide that plays an important role in nociception and is released by the primary somatosensory afferents in the spinal cord.

C-afferents

 $\begin{array}{l} Unmyelinated \mbox{ fibres,} \\ 0.4-1.2 \ \mu m \mbox{ in diameter,} \\ conducting \ nerve \ impulses \\ at \ a \ velocity \ of \ 0.7-2.3 \ ms^{-1}. \\ They \ conduct \ secondary, \\ delayed \ pain. \end{array}$

$A\delta$ afferents

Thinly myelinated nerve fibres with a conduction velocity of $10-30~{\rm ms^{-1}}$ that convey nociceptive information to the spinal cord. These receptors convey first, sharp, pricking pain and are located mainly on hairy skin.

$A\beta$ fibres

Large-diameter myelinated fibres that have a conduction velocity of ~40 ms⁻¹ and normally carry non-nociceptive information.

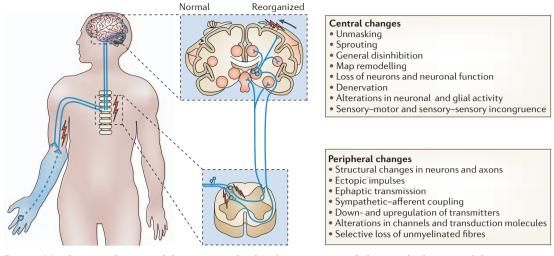

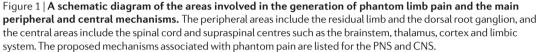

the SI cortex (see also Cronholm⁵¹). In support of this, they showed a point-to-point correspondence between stimulation sites and areas of sensation from the mouth to the phantom in arm amputees (that is, a "thumb in cheek"⁵² map of stimulation sites on the face and corresponding sensation in the phantom hand). They called this phenomenon topographical remapping, assuming that it was based on parallel processes in the SI cortex. However, it was shown that referred phantom sensations in arm amputees can be elicited from the toe⁵³, which is far removed from the representation of the arm in the SI cortex, which suggests that other areas could be involved in the generation of referred sensation.

It has been reported that topographical referred phantom sensations occur in only a small percentage of amputees54, whereas phantom limb pain is common; this suggests that referred phantom sensation and phantom pain might be related to different central processes. Moreover, Halligan et al.55 showed that topographical remapping can completely change over time. Imaging studies have reported that upper extremity amputees actually show a shift of the mouth into the hand representation in the SI cortex^{56,57}. Another study⁵⁸ provided evidence that these cortical changes are less related to referred phantom sensations, but rather have a close association with phantom limb pain (FIG. 2). The larger the shift of the mouth representation into the zone that formerly represented the arm, the more pronounced the phantom limb pain. These reorganizational shifts in the SI cortex have been replicated in several studies54,59 and have also been described for the motor cortex^{60,61}, where a similar close association between map reorganization and the magnitude of phantom limb pain was described62-64.

Computational models of deafferentation and related phenomena have suggested that peripheral factors can enhance the central reorganization of neuronal networks. Therefore, abnormal noise-like input that might originate from a neuroma in the residual limb could greatly enhance the amount of central map reorganization⁶⁵. Map reorganization might also be enhanced by the selective loss of C-fibres that occurs after amputation¹⁸, as C-fibres seem to have a special role in the maintenance of cortical maps⁶⁶.

The extent of reorganizational changes along the neuraxis might depend greatly on the developmental stage of the CNS. The consequences of limb amputation have been compared in the cortex, brainstem and dorsal horn in adult and juvenile rats, and have shown that amputation in adulthood leads mainly to cortical changes whereas amputation at a younger age causes more comprehensive reorganization along the neuraxis⁶⁷. Several stages of cortical reorganization can be differentiated^{68,69}. The first relates to the unmasking of normally inhibited connections. Unmasking of latent excitatory synapses can be secondary to the increased release of excitatory neurotransmitters, increased density of postsynaptic receptors, changes in conductance of the neuronal membrane, decreased inhibitory inputs or the removal of inhibition from excitatory inputs⁷⁰. The data suggest that the excitatory activation could be the result of loss of GABA-mediated inhibition71,72. In fact, several studies have shown enhanced cortical excitability in patients with phantom limb pain73,74. A second stage involves structural changes such as axonal sprouting, as well as alterations in synaptic strength. Finally, use-dependent plasticity might lead to additional changes based on Hebbian learning and long-term potentiation⁷⁵.

Alterations in sensory and motor feedback. Research into illusory perceptions, such as the perception of body ownership of a rubber hand⁷⁶ (BOX 1) has shown that not only the SI cortex but also frontal and parietal areas are involved in the perception of abnormal somatosensory phenomena, and might also have a role in phantom sensation and phantom pain. It has been suggested that

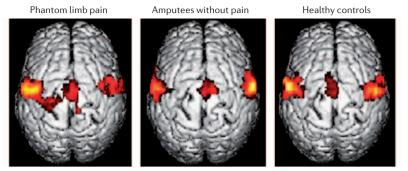

Figure 2 | **Cortical changes related to phantom limb pain.** Functional MRI data from seven patients with phantom limb pain, seven amputees without pain and seven healthy controls during a lip pursing task. Activation in primary somatosensory and motor cortices is unaltered in amputees without pain and is similar to that of healthy controls. In the amputees with phantom limb pain the cortical representation of the mouth extends into the region of the hand and arm. Reproduced, with permission, from REF. 64 © (2001) Oxford Univ. Press.

abnormal painful sensations might be related to the incongruence of motor intention and sensory feedback and a corresponding activation of frontal and parietal brain areas⁷⁷. In line with this suggestion, one study used a mirror to create a discrepancy between actual and seen movement (movement seen in the mirror is discrepant from the movement behind the mirror if both arms perform asynchronous movements)⁷⁸. The authors reported the presence of painful and non-painful paraesthesias as a consequence of the incongruent movement condition and suggested that sensorimotor incongruence might cause the abnormal sensations seen in many neuropathic pain syndromes. However, it has been pointed out that this was not a controlled study, and that the role of these central disturbances in perceptual and motor processing for phantom pain and phantom phenomena remains to be determined⁷⁹.

Telescoping is another phenomenon that is frequently observed in amputees and refers to perceived changes in the size and length of the phantom, which can even retract into the stump (FIG. 3). Whereas telescoping was previously thought to be a sign of adaptive plasticity, it is actually related to increased levels of phantom pain⁵⁴. The research into illusory perceptions and imagery in other sensory domains has shown that the primary cortical areas respond to the perceived and not the actual input into the respective sensory system⁸⁰. Extended phantoms might therefore provide ongoing motor and sensory feedback to the area that previously represented the amputated limb, whereas telescoped phantoms activate areas remote from the limb representation. So, the continued perception of extended phantoms might reverse maladaptive cortical changes. Functional MRI data from subjects with varying degrees of telescoping show that the cortical representation of the phantom movement actually follows the location of the perceived movement and is not statically fixed in the cortical representation zone of the hand (H.F. et al., unpublished observations) (FIG. 3). These data support the notion that visual, sensory and motor feedback to the cortex might be an important determinant of phantom

limb phenomena and pain that needs to be further investigated. These hypotheses might also be important for our understanding of chronic painful and non-painful symptoms in both neuropathic and other types of pain in general.

The pain memory hypothesis. Sometimes pain in the phantom is similar to the pain that existed in the limb prior to amputation. The likelihood of this ranges from 10-79% in different reports, and depends on the type and time of assessment^{81,82}. It has been proposed that pain memories established prior to the amputation are powerful elicitors of phantom limb pain^{83,84}. Pain memories might be implicit; the term implicit pain memory refers to central changes related to nociceptive input that lead to subsequent altered processing of the somatosensory system and do not require changes in conscious processing of the pain experience⁸⁵. In patients with chronic back pain, it was shown that increasing chronicity is correlated with an increase in the representation zone of the back in the SI cortex, and it was also reported that the experience of acute pain alters the map in the SI cortex⁸⁶. These data indicate that long-lasting noxious input might lead to long-term changes at the central, and especially at the cortical, levels that affect the later processing of somatosensory input.

It has long been known that the SI cortex is involved in the processing of pain and that it might be important for the sensory-discriminative aspects of the pain experience⁸⁷. There have also been reports that phantom limb pain was abolished after the surgical removal of portions of the SI cortex, and that stimulation of this area evoked phantom limb pain^{88,89}. If a somatosensory pain memory has been established with an important neural correlate in spinal and supraspinal structures, such as in the SI cortex, subsequent deafferentation and an invasion of the amputation zone by neighbouring input might preferentially activate neurons that code for pain. As the cortical area that receives input from the periphery seems to stay assigned to the original zone of input, the activation in the cortical zone representing the amputated limb is referred to this limb and could be interpreted as phantom sensation and phantom limb pain⁹⁰.

Several prospective studies^{82,91} have shown that chronic pain before the amputation predicts later phantom limb pain, therefore supporting the pain memory hypothesis. However, these samples included few traumatic amputees and mainly amputees with long-standing prior pain problems, in whom pain memories can have developed over a long time period. In traumatic amputees, additional factors relating to the surgery, such as type of anaesthesia, and pre- and postoperative pain, could be important. Nevertheless, the pain memory hypothesis is also supported by the relatively modest effects of preemptive analgesia92. On the basis of the idea that the afferent barrage of nociceptive input might not be sufficiently inhibited by central anaesthesia, peripheral anaesthesia is added for some time before and during surgery to prevent central sensitization from occurring93. However,

Box 1 | Incongruence phenomena, bodily symptoms and illusory perceptions

In recent years, the preconditions and neural correlates of a number of illusory somatosensory phenomena have been investigated and might shed light on the understanding of phantom phenomena and phantom pain. Sensory illusions such as the tactile funnelling illusion⁸⁰, during which the simultaneous presentation of brief stimuli at multiple points on the skin produces a single focal sensation at the centre of the stimulus pattern even when no physical stimulus occurs at that site, have been shown to have a percept-related and not a stimulation-related representation in the primary somatosensory (SI) cortex. These data not only indicate that the brain processes the perceptual, and not the physical, properties of sensory stimulation but also that these integrative processes occur early in the SI cortex.

Illusory phenomena, however, involve additional brain regions when the perception of the body and of individual body parts is involved, as in phantom sensations. Here, bottom-up processes of visuotactile integration and top-down processes that originate from the representation of one's own body are important in generating illusions of body ownership, such as in the rubber hand illusion. In this illusion, synchronous input from the actual and the rubber hand, related to synchronous stroking of the actual and the fake hand, produce the feeling of ownership of the artificial hand¹¹³. If the rubber hand is in an implausible position with respect to the normal body schema, the illusion does not occur. Whereas synchronous stimulation can lead to the illusion of body ownership, asynchronous stimulation in one sensory modality or between the senses can lead to abnormal sensory perception⁷⁸ and mismatch-related activations in ventral premotor and parietal regions¹¹⁴. The extent to which the restoration of homeostatic processes and of an intact body schema takes part in these perceptual phenomena needs to be determined¹¹⁵. The exploration of the preconditions and neural correlates of such illusory perceptions might shed light on the experience of phantom phenomena and unusual bodily sensations, somatosensory misperceptions and phantom pain.

a controlled study in amputees showed that pre-emptive analgesia did not significantly reduce the incidence of phantom limb pain94, although the addition of an NMDA receptor antagonist in the peri-operative phase extending into the postoperative weeks might have beneficial results95. This effect could be due to the erasure of preexisting, and the prevention of postoperatively acquired, somatosensory pain memories. The fact that pre-existing sensitivities in the processing of nociceptive stimulation might be important is also underscored by the finding that pain pressure thresholds before the amputation predict phantom limb pain after the amputation⁹⁶. To our knowledge, no study has examined the extent to which prior pain experience in general might contribute to phantom limb pain. Research on pain experiences in the perinatal phase has shown that sensitization occurs that could then predispose individuals to chronic pain development^{97,98}. Later life experience and modelling might have similar effects. The role of insufficient postoperative pain management has so far probably been underestimated99, and more longitudinal research is needed to test the pain memory hypothesis.

Affective and motivational aspects of pain. It is likely that reorganization following amputation occurs not only for the areas involved in sensory-discriminative aspects of pain, but also for those brain regions that mediate affective-motivational aspects of pain, such as the insula, anterior cingulate and frontal cortices¹⁰⁰. A close relationship has been shown between activation of the anterior cingulate cortex and phantom limb pain after induced phantom pain by hypnotic suggestion¹⁰¹. Another study observed a potentiation of sensory responses in the anterior cingulate cortex of rats following limb amputation¹⁰². The role of affective and motivational factors in phantom limb pain is also underscored by the fact that several studies could predict the severity of phantom limb pain from depression and coping-related variables8. These factors need to be explored in greater detail.

Implications for the treatment of phantom pain

Several studies, including large surveys of amputees, have shown that most currently available treatments for phantom limb pain, which range from analgesic and antidepressant medication to stimulation, are ineffective and fail to consider the mechanisms that underlie production of the pain⁸³. On the basis of the findings on CNS plasticity related to phantom pain, experimental methods that affect neuroplasticity as well as memory formation and maintenance might positively influence phantom limb pain.

Work in healthy animals and humans on stimulationinduced plasticity has shown that extensive, behaviourally relevant stimulation of a body part leads to an alteration of its cortical representation zone^{103,104}. In patients with phantom limb pain, intensive use of a myoelectric prosthesis is positively correlated with both reduced phantom limb pain and reduced cortical reorganization¹⁰⁵. When cortical reorganization was partialled out, the relationship between prosthesis use and reduced phantom limb pain was no longer significant, suggesting that cortical reorganization mediates this relationship. An alternative approach in patients in whom prosthesis use is not viable is the application of behaviourally relevant stimulation. A 2 week regimen that consisted of daily discrimination training of electrical stimuli to the stump led to significant improvements in phantom limb pain and a significant reversal of cortical reorganization as assessed with neuroelectric source imaging¹⁰⁶. A control group of patients who received standard medical treatment and general psychological counselling in this time period did not show similar changes in cortical reorganization and phantom limb pain. The basic idea of the treatment was to provide input into the amputation zone and thereby undo the reorganizational changes that occurred subsequent to the amputation. This effect was replicated by asynchronous stimulation of the mouth and stump in upper extremity amputees107.

Similar effects on phantom pain and cortical activation were reported for imagined movement of the phantom¹⁰⁸. Mirror treatment (where a mirror is used to trick

Myoelectric prosthesis

A motor-driven prosthesis that can, for example, be used for grip movements and is operated through the use of electromyographic signals from muscles.

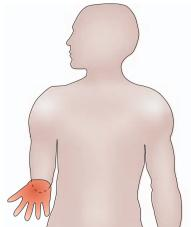

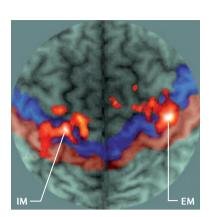

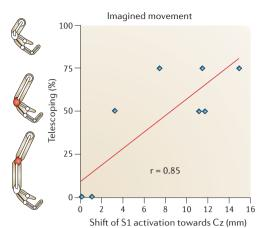

Figure 3 | **Brain correlates of the telescoping phenomenon.** The phenomenon of telescoping refers to the shrinking and retraction of the phantom towards the residual limb (left). The middle panel shows brain activation related to the imagined movement (IM) of telescoped and non-telescoped phantoms. The representation of the movement in the primary somatosensory (SI) cortex (red shading) follows the perceived location of the movement (opening and closing of the hand) and not the actual anatomical location (hand area). Completely telescoped phantoms create activity in the cortical region that represents the shoulder, partially telescoped phantoms in the hand region. EM denotes the cortical activation related to executed movements of the intact hand and

indicates where the representation of the hand in the SI cortex is located. The right panel shows the correlation coefficient that was computed for the amount of telescoping (0–100%) and the activation related to the perceived movement of the phantom in the SI cortex with the distance of the maximally activated voxels from the central midline position of the cortex (Cz) computed in millimetres. The correlation was significant in the SI, but not in the primary motor cortex (blue shading). This indicates that pain-free amputees might experience reactivation of the deafferented cortical representation zone related to that hand, whereas amputees without pain might not, which could be related to their pain. The data also indicate that this effect might originate directly in the SI cortex, and is not mediated by the motor cortex.

Complex regional pain syndrome

(CRPS). A chronic neuropathic pain syndrome of two types. CRPS1 occurs most often in the arms or legs after a minor or major injury and is accompanied by severe pain, swelling, oedema, sudomotor abnormalities and increased sensitivity to touch. CRPS2 is related to an identified nerve injury. the brain into perceiving movement of the phantom when the intact limb is moved) might be effective but has so far been tested only in an anecdotal manner for phantom limb pain^{109,110}, although it effectively reduces pain in complex regional pain syndrome¹¹¹. Pharmacological interventions that target either neuroplastic changes or memory mechanisms (which have overlapping targets) should also be effective. These might include NMDA receptor antagonists, GABA agonists or anticonvulsive agents, to mention only a few options. Stimulation of cortical areas that are hyperactive by transcranial magnetic stimulation or direct current stimulation might also be viable options¹¹². These approaches are based on the idea that cortical hyperexcitability, which contributes to pain, could be reduced by setting a 'virtual' lesion in the overactive cortical representation zone.

Conclusions and future directions

The mechanisms underlying the painful perception of a missing body part are still unclear. Changes at sensitized and reorganized nerve endings feed into the nervous system and trigger secondary alterations in somatosensory processing systems. Reorganization of the cortical body map seems to be an important element in distinguishing painful from non-painful phantom sensations. However, the extent to which these brain-related neuroplastic changes depend on alterations in the periphery, spinal cord or in the genetic constitution is still not clear, and needs to be examined. Nevertheless, these neuroplastic changes related to phantom limb pain might represent a promising therapeutic target and should therefore be explored to improve the prevention and treatment of this phenomenon.

- Hunter, J. P., Katz, J. & Davis, K. D. The effect of tactile and visual sensory inputs on phantom limb awareness. *Brain* 126, 579–589 (2003).
- Nikolajsen, L. J. & Jensen, T. S. in Wall and Melzack's Textbook of Pain (eds Koltzenburg, M. & McMahon, S. B) 961–971 (Elsevier, Amsterdam, 2005).
 A comprehensive overview of factors that contribute to phantom limbs, and treatment options.
- Rothemund, Y., Grüsser, S. M., Liebeskind, U., Schlag, P. M. & Flor, H. Phantom phenomena in mastectomized patients and their relation to chronic and acute pre-mastectomy pain. *Pain* **107**, 140–146 (2004).
- Melzack, R. & Loeser, J. D. Phantom body pain in paraplegics: evidence for a 'central pattern generating mechanism' for pain. *Pain* 4, 195–210 (1978).
- Waxman, S. G. & Hains, B. C. Fire and phantoms after spinal cord injury: Na⁺ channels and central pain. *Trends Neurosci.* 29, 207–215 (2006).
 An overview of molecular mechanisms of pain after spinal cord injury.

- Hill, A. Phantom limb pain: a review of the literature on attributes and potential mechanisms. *J. Pain Symptom Manage.* **17**, 125–142 (1999).
- Houghton, A. D., Nicholls, G., Houghton, A. L., Saadah, E. & McColl, L. Phantom pain: natural history and association with rehabilitation. *Ann. R. Coll. Surg. Engl.* **76**, 22–25 (1994).
- Ephraim, P. L., Wegener, S. T., MacKenzie, E. J., Dillingham, T. R. & Pezzin, L. E. Phantom pain, residual limb pain, and back pain in amputees: results of a national survey. *Arch. Phys. Med. Rehabil.* 86, 1910–1919 (2005).
- Lacoux, P. A., Crombie, I. K. & Macrae, W. A. Pain in traumatic upper limb amputees in Sierra Leone. *Pain* 99, 309–312 (2002).

 Wilkins, K. L., McGrath, P. J., Finley, G. A. & Katz, J. Phantom limb sensation and phantom limb pain in child and adolescent amputees. *Pain* 78, 7–12 (1998).

 Saadah, E. S. M. & Melzack, R. Phantom limb experiences in congenital limb-deficient adults. *Cortex* 30, 479–485 (1994).

- Sherman, R. A., Arena, J. G., Sherman, C. J. & Ernst, J. L. The mystery of phantom limb pain: growing evidence for psychophysiological mechanisms. *Biofeedback Self Regul.* 14, 267–280 (1989).
- Jensen, T. S., Krebs, B., Nielsen, J. & Rasmussen, P. Immediate and long-term phantom limb pain in amputees: incidence, clinical characteristics and relationship to pre-amputation limb pain. *Pain* 21, 267–278 (1985).
- Yarnitski, D., Barron, S. A. & Bental, E. Disappearance of phantom pain after focal brain infarction. *Pain* 32, 285–287 (1988).
- Jänig, W. & McLachlan, E. On the fate of sympathetic and sensory neurons projecting into a neuroma of the superficial peroneal nerve in the cat. J. Comp. Neurol. 225, 302–311 (1984).
- Fried, K., Govrin-Lippman, R., Rosenthal, F., Ellisman, M. H. & Devor, M. Ultrastructure of afferent axon endings in a neuroma. *J. Neurocytol.* **20**, 682–701 (1991).

- Wall, P. D. & Gutnick, M. Ongoing activity in peripheral nerves: the physiology and pharmacology of impulses originating from a neuroma. *Exp. Neurol.* 43, 580–593 (1974).
- Devor, M. in *Wall and Melzack's Textbook of Pain* (eds Koltzenburg, M. & McMahon, S. B.) 905–927 (Elsevier, Amsterdam, 2005).
- Devor, M. Sodium channels and mechanisms of neuropathic pain. *J. Pain* 7, S3–S12 (2006).
- Gorodetskaya, N., Constantin, C. & Jänig, W. Ectopic activity in cutaneous regenerating afferent nerve fibers following nerve lesion in the rat. *Eur. J. Neurosci.* 18, 2487–2497 (2003).
- Blumberg, H. & Jänig, W. Activation of fibers via experimentally produced stump neuromas of skin nerves: ephaptic transmission or retrograde sprouting? *Exp. Neurol.* **76**, 468–482 (1982).
- Nyström, B. & Hagbarth, K. E. Microelectrode recordings from transected nerves in amputees with phantom limb pain. *Neurosci. Lett.* 27, 211–216 (1981).
- Chen, Y., Michaelis, M., Jänig, W. & Devor, M. Adrenoreceptor subtype mediating sympatheticsensory coupling in injured sensory neurons. J. Neurophysiol. 76, 3721–3730 (1996).
- Schory Organica Tensional Schory (Edition).
 Neurophysiol. 76, 3721–3730 (1996).
 Katz, J. Psychophysiological contributions to phantom limbs. *Can. J. Psychiatry* 37, 282–298 (1992).
 A comprehensive discussion of psychophysiological factors in phantom pain.
- Chabal, C., Jacobson, L., Russell, L. C. & Burchiel, K. J. Pain response to perineuromal injection of normal saline, epinephrine, and lidocaine in humans. *Pain* 49, 9–12 (1992).
- Fagius, J., Nordin, M. & Wall, M. Sympathetic nerve activity to amputated lower leg in humans. Evidence of altered skin vasoconstrictor discharge. *Pain* **98**, 37–45 (2002).
- Birbaumer, N. *et al.* Effects of regional anesthesia on phantom limb pain are mirrored in changes in cortical reorganization. *J. Neurosci.* **17**, 5503–5508 (1997).
- Baron, R. & Maier, C. Phantom limb pain: are cutaneous nociceptors and spinothalamic neurons involved in the signaling and maintenance of spontaneous and touch-evoked pain? A case report. *Pain* 60, 223–228.
- Schmidt, A. P., Takahashi, M. E. & de Paula Posso, I. Phantom limb pain induced by spinal anesthesia. *Clinics* **60**, 263–264 (2005).
 Woolf, C. J. & Salter, M. W. in *Wall and Melzack's*
- Woolf, C. J. & Salter, M. W. in *Wall and Melzack's Textbook of Pain* (eds Koltzenburg, M. & McMahon, S. B.) 91–105 (Elsevier, Amsterdam, 2005).
- Woolf, C. J. Dissecting out mechanisms responsible for peripheral neuropathic pain: implications for diagnosis and therapy. *Life Sci.* 74, 2605–1510 (2004).
- Moore, K. A. *et al.* Partial peripheral nerve injury promotes a selective loss of CABAergic inhibition in the superficial dorsal horn of the spinal cord. *J. Neurosci.* 22, 6724–6731 (2002).
- Coull, J. A. *et al.* BDNF from microglia causes the shift in neuronal anion gradient underlying neuropathic pain. *Nature* **438**, 1017–1021 (2005).
- Wang, S. *et al.* A rat model of unilateral hindpaw burn injury: slowly developing rightwards shift of the morphine dose-response curve. *Pain* **116**, 87–95 (2005).
- Wiesenfeld-Hallin, Z, Xu, X. J. & Hökfelt, T. The role of spinal cholecystokinin in chronic pain states. *Pharmacol. Toxicol.* **91**, 398–403 (2002).
- Pharmacol. Toxicol. 91, 398–403 (2002).
 Torsney, C. & MacDermott, A. B. Disinhibition opens the gate to pathological pain signaling in superficial neurokinin 1 receptor-expressing neurons in rat spinal cord. J. Neurosci. 26, 1833–1843 (2006).
- Ueda, H. Molecular mechanisms of neuropathic painphenotypic switch and initiation mechanisms. *Pharmacol. Ther.* **109**, 57–77 (2006).
- Devor, M. & Wall, P. D. Reorganisation of spinal cord sensory map after peripheral nerve injury. *Nature* 276, 75–76 (1978).
- Swanson, L. W. Mapping the human brain: past present, and future. *Trends Neurosci.* 18, 471–474 (1995).
- Florence, S. L., Taub, H. B. & Kaas, J. H. Large-scale sprouting of cortical connections after peripheral injury in adult macaque monkeys. *Science* 282, 1117–1121 (1998).
- Davis, K. D. *et al.* Phantom sensations generated by thalamic microstimulation. *Nature* **391**, 385–387 (1998).
 In this study phantom sensation was elicited by

In this study phantom sensation was elicited by thalamic stimulation in human amputees.

- Jones, E. G. & Pons, T. P. Thalamic and brainstem contributions to large-scale plasticity of primate somatosensory cortex. *Science* 282, 1121–1125 (1998).
- Wu, C. W. & Kaas, J. H. The effects of long-standing limb loss on anatomical reorganization of the somatosensory afferents in the brainstem and spinal cord. *Somatosens. Mot. Res.* 19, 153–163 (2002).
- Kaas, J. H., Florence, S. L. & Jain, N. Subcortical contributions to massive cortical reorganization. *Neuron* 22, 657–660 (1999).
- Jain, N., Florence, S. L., Qi, H. X. & Kaas, J. H. Growth of new brainstem connections in adult monkeys with massive sensory loss. *Proc. Natl Acad. Sci. USA* 97, 5546–5550 (2000).
- Ergenzinger, E. R., Glasier, M. M., Hahm, J. O. & Pons, T. P. Cortically induced thalamic plasticity in the primate somatosensory system. *Nature Neurosci.* 1, 226–229 (1998).
- Kaas, J. H. Is most of neural plasticity in the thalamus cortical? *Proc. Natl Acad. Sci. USA* 96, 7622–7623 (1999).
- Merzenich, M. M. *et al.* Somatosensory cortical map changes following digit amputation in adult monkeys. *J. Comp. Neurol.* **224**, 591–605 (1984).
 Pons, T. P. *et al.* Massive cortical reorganization after
- Pons, T. P. et al. Massive cortical reorganization after sensory deafferentation in adult macaques. *Science* 252, 1857–1860 (1991).
 Revealed massive changes in the cortical map
- related to dorsal rhizotomies in adult monkeys. 50. Ramachandran, V. S., Rogers-Ramachandran, D. &
- Stewart, M. Perceptual correlates of massive cortical reorganization. *Science* 258, 1159–1160 (1992).
 Cronholm, B. Phantom limbs in amputees. A study of
- Cronnoim, B. Phantom limbs in amputees. A study of changes in the integration of centripetal impulses with special reference to referred sensations. *Acta Psuchiatr. Neurol. Scand. Suppl.* **72**, 1–310 (1951).
- Psychiatr. Neurol. Scand. Suppl. 72, 1–310 (1951).
 Halligan, P. W., Marshall, J. C., Wade, D. T., Davey, J. & Morrisson, D. Thumb in cheek? Sensory reorganization and perceptual plasticity after limb amputation. Neuroreport 4, 233–236 (1993).
- Grüsser, S. M. *et al.* Remote activation of referred phantom sensation and cortical reorganization in human upper extremity amputees. *Exp. Brain Res.* 154, 97–102 (2004).
- Grüsser, S. M. *et al.* The relationship of perceptual phenomena and cortical reorganization in upper extremity amputees. *Neuroscience* **102**, 263–272 (2001).
- Halligan, P. W., Marshall, J. C. & Wade, D. T. Sensory disorganization and perceptual plasticity after limb amputation: a follow-up study. *Neuroreport* 27, 1341–1345 (1994).
- 56. Yang, T. T. *et al.* Sensory maps in the human brain. *Nature* **368**, 592–593 (1994).
- Elbert, T. R. *et al.* Extensive reorganization of the somatosensory cortex in adult humans after nervous system injury. *Neuroreport* 5, 2593–2597 (1994).
 Flor, H. *et al.* Phantom-limb pain as a perceptual
- Flor, H. *et al.* Phantom-limb pain as a perceptual correlate of cortical reorganization following arm amputation. *Nature* **375**, 482–484 (1995).
 Showed a close association between the magnitude of map changes in the SI cortex and the severity of phantom limb pain.
- Flor, H. *et al.* Cortical reorganization and phantom phenomena in congenital and traumatic upper-extremity amputees. *Exp. Brain Res.* **119**, 205–212 (1998).
- Wu, C. W. & Kaas, J. H. Reorganization in primary motor cortex of primates with long-standing therapeutic amputations. *J. Neurosci.* 19, 7679–7697 (1999).
- Cohen, L. G., Bandinelli, S., Findley, T. W. & Hallett, M. Motor reorganization after upper limb amputation in man. A study with focal magnetic stimulation. *Brain* 114, 615–627 (1991).
- Karl, A., Mühlnickel, W., Kurth, R. & Flor, H. Neuroelectric source imaging of steady-state movement-related cortical potentials in human upper extremity amputees with and without phantom limb pain. *Pain* 110, 90–102 (2004).
- Lotze, M., Flor, H., Grodd, W., Larbig, W. & Birbaumer, N. Phantom movements and pain: an fMRI study in upper limb amputees. *Brain* 124, 2268–2277 (2001).
- Spitzer, M., Böhler, P., Weisbrod, M. & Kischka, U. A neural network model of phantom limbs. *Biol. Cybern.* **72**, 197–206 (1995).

- Calford, M. B. & Tweedale, R. C-fibres provide a source of masking inhibition to primary somatosensory cortex. *Proc. Biol. Sci.* 243, 269–275 (1991).
- Bowlus, T. H. *et al.* Comparison of reorganization of the somatosensory system in rats that sustained forelimb removal as neonates and as adults. *J. Comp. Neurol.* 465, 335–348 (2003).
- Churchill, J. D., Muja, N., Myers, W. A., Besheer, J. & Garraghty, P. E. Somatotopic consolidation: a third phase of reorganization after peripheral nerve injury in adult squirrel monkeys. *Exp. Brain Res.* **118**, 189–196 (1998).
- Churchill, J. D., Tharp, J. A., Wellman, C. L., Sengelaub, D. R. & Garraghty, P. E. Morphological correlates of injury-induced reorganization in primate somatosensory cortex. *BMC Neurosci.* 5, 43 (2004).
 Kaas, J. H. & Florence, S. L. Mechanisms of
- Kaas, J. H. & Florence, S. L. Mechanisms of reorganization in sensory systems of primates after peripheral nerve injury. *Adv. Neurol.* **73**, 147–158 (1997).
- Levy, L. M., Ziemann, U., Chen, R. & Cohen, L. G. Rapid modulation of GABA in sensorimotor cortex induced by acute deafferentation. *Ann. Neurol.* 52, 755–761 (2005).
- Canu, M. H. et al. Concentration of amino acid neurotransmitters in the somatosensory cortex of the rat after surgical or functional deafferentation. *Exp. Brain Res.* 173, 623–628 (2006).
- 73. Larbig, W. *et al.* Evidence for a change in neural
 75. Comparison of the second seco
- processing after amputation. Pain 67 275–283 (1996).
 74. Karl, A., Diers, M. & Flor, H. P300-amplitudes in upper limb amputees with and without phantom limb pain in a visual oddball paradigm. Pain 110, 40–46
- (2004).
 75. Elbert, T. *et al.* Input-increase and input-decrease types of cortical reorganization after upper extremity amputation in humans. *Exp. Brain Res.* **117**, 161–164 (1997).
- Ehrsson, H. H., Spence, C. & Passingham, R. E. That's my handl Activity in premotor cortex reflects feeling of ownership of a limb. *Science* **305**, 875–877 (2004).
- Harris, A. J. Cortical origin of pathological pain. Lancet 354, 1464–1466 (1999).
- McCabe, C. S., Haigh, R. C., Halligan, P. W. & Blake, D. R. Simulating sensory-motor incongruence in healthy volunteers: implications for a cortical model of pain. *Rheumatology* 44, 509–516 (2005).
 Moseley, G. L. & Gandevia, S. C. Sensory-motor
- Moseley, G. L. & Gandevia, S. C. Sensory-motor incongruence and reports of 'pain'. *Rheumatology* 44, 1083–1085 (2005).
- Chen, L. M., Friedman, R. M. & Roe, A. W. Optical imaging of a tactile illusion in area 3b of the primary somatosensory cortex. *Science* **302**, 881–885 (2003).
- Katz, J. & Melzack, R. Pain 'memories' in phantom limbs: review and clinical observations. *Pain* 43, 319– 336 (1990).

These authors were the first to describe the concept of pain memories in phantom limbs.

- Nikolajsen, L., Ilkjaer, S., Kroner, K., Christensen, J. H. & Jensen, T. S. The influence of preamputation pain on postamputation stump and phantom pain. *Pain* **72**, 393–405 (1997).
- Flor, H. Phantom-limb pain: characteristics, causes, and treatment. *Lancet Neurol.* 1, 182–189 (2002).
- Flor, H. The functional organization of the brain in chronic pain. *Prog. Brain Res.* **129**, 313–322 (2000).
- Flor, H., Braun, C., Elbert, T. & Birbaumer, N. Extensive reorganization of primary somatosensory cortex in chronic back pain patients. *Neurosci. Lett.* 224, 5–8 (1997).
- Soros, P. et al. Functional reorganization of the human primary somatosensory cortex after acute pain demonstrated by magnetoencephalography. *Neurosci. Lett.* 298, 195–198 (2001).
- Kenshalo, D. R. & Willis, W. D. in *Pain and the Cerebral Cortex* (ed. Peters, A.) 153–212 (Plenum, New York, 1991).
- Head, H. & Holmes, G. Sensory disturbances from cerebral lesions. *Brain* 34, 102–254 (1911).
- Appenzeller, O. & Bicknell, J. M. Effects of nervous system lesions on phantom experience in amputees. *Neurology* 19, 141–146 (1969).
- Doetsch, G. S. Perceptual significance of somatosensory cortical reorganization following peripheral denervation. *NeuroReport* 9, 29–35 (1998).
- Hanley, M. A. *et al.* Preamputation pain and acute pain predict chronic pain after lower extremity amputation. *J. Pain* (in the press).

- Jensen, T. S. & Nikolajsen, L. Pre-emptive analgesia in postamputation pain: an update. *Prog Brain Res.* 129, 493–503 (2000).
- Woolf, C. J. & Chong, M. S. Preemptive analgesia treating postoperative pain by preventing the establishment of central sensitization. *Anesth. Analg.* 77, 362–379 (1993).
- Nikolajsen, L., İlkjaer, S., Christensen, J. H., Krøner, K. & Jensen, T. S. Randomised trial of epidural bupivacaine and morphine in prevention of stump and phantom pain in lower-limb amputation. *Lancet* **350**, 1353–1357 (1997).
 This controlled study showed no added effect of pre-emptive analgesia for the prevention of phantom limb pain.
- Wiech, K. *et al.* Prevention of phantom limb pain and cortical reorganization in the early phase after amputation in humans. *Soc. Neurosci. Abstr.* 28, 163.9 (2001).
- Nikolajsen, L., Ilkjaer, S. & Jensen, T. S. Relationship between mechanical sensitivity and postamputation pain: a prospective study. *Eur. J. Pain* 4, 327–334 (2000).
- Ruda, M. A., Ling, Q. D., Hohmann, A. G., Peng, Y. B. & Tachibana, T. Altered nociceptive neuronal circuits after neonatal peripheral inflammation. *Science* 289, 628–631 (2000).
 Showed that neonatal pain leads to the alteration of nociceptive circuits, therefore supporting the
- idea of pain memories.
 98. Hermann, C., Hohmeister, J., Demirakca, S., Zohsel, K. & Flor, H. Long-term alteration of sensory perception and pain sensitivity in school-aged children with early pain experiences. *Pain* [in the press].
- Wilder-Smith, O. H. & Arendt-Nielsen, L. Postoperative hyperalgesia: its clinical importance and relevance. *Anesthesiology* **104**, 601–607 (2006).
- 100. Rosen, G. *et al.* Different brain areas activated during imagery of painful and non-painful 'finger movements'

in a subject with an amputated arm. *Neurocase* 7, 255–260 (2001).

- Willoch, F. et al. Phantom limb pain in the human brain: unraveling neural circuitries of phantom limb sensations using positron emission tomography. Ann. Neurol. 48, 842–849 (2000).
- 102. Wei, F. & Zhuo, M. Potentiation of sensory responses in the anterior cingulate cortex following digit amputation in the anaesthetised rat. J. Physiol. 532, 823–833 (2001).
- 103. Recanzone, G. H., Merzenich, M. M., Jenkins, W. M., Grajski, K. A. & Dinse, H. R. Topographic reorganization of the hand representation in cortical area 3b owl monkeys trained in a frequencydiscrimination task. *J. Neurophysiol.* **67**, 1031–1056 (1992).
- 104. Elbert, T., Pantev, C., Wienbruch, C., Rockstroh, B. & Taub, E. Increased cortical representation of the fingers of the left hand in string players. *Science* 270, 305–307 (1995).
- Lotze, M. *et al.* Does use of a myoelectric prosthesis reduce cortical reorganization and phantom limb pain? *Nature Neurosci.* 2, 501–502 (1999).
- Flor, H., Denke, C., Schaefer, M. & Grüsser, S. Effect of sensory discrimination training on cortical reorganisation and phantom limb pain. *Lancet* 357, 1763–1764 (2001).
- 107. Huse, E., Preissl, H., Larbig, W. & Birbaumer, N. Phantom limb pain. *Lancet* **358**, 1015 (2001).
- Influence 233, 1013 (2007).
 Giraux, P. & Sirigu, A. Illusory movements of the paralyzed limb restore motor cortex activity. *Neuroimage* 20, 107–111 (2003).
- 109. Ramachandran, V. S. & Rogers-Ramachandran, D. Synesthesia in phantom limbs induced with mirrors. *Proc. R. Soc. Lond. B Biol. Sci.* 263, 377–386 (1996).
- MacLachlan, M., McDonald, D. & Waloch, J. Mirror treatment of lower limb phantom pain: a case study. *Disabil. Rehabil.* 26, 901–904 (2004).
- 111. Moseley, G. L. Is successful rehabilitation of complex regional pain syndrome due to sustained attention to

the affected limb? A randomised clinical trial. *Pain* **114**, 54–61 (2005).

Showed specific effects on pain related to hand laterality recognition, imagined movement and mirror training in complex regional pain syndrome.

- 112. Fregni, F. et al. A sham-controlled, phase II trial of transcranial direct current stimulation for the treatment of central pain in traumatic spinal cord injury. Pain 122, 197–209 (2006).
- 113. Ehrsson, H. H., Holmes, N. P. & Passingham, R. E. Touching a rubber hand: feeling of body ownership is associated with activity in multisensory brain areas. *J. Neurosci.* 25, 10564–10573 (2005).
- 114. Fink, G. R. *et al.* The neural consequences of conflict between intention and the senses. *Brain* **122**, 497–512 (1999).
- Craig, A. D. How do you feel? Interoception: the sense of the physiological condition of the body. *Nature Rev. Neurosci.* 3, 655–666 (2002).

Acknowledgements

This article is dedicated to the memory of T. Pons, whose work inspired many of the findings reported here. This work was supported by the Deutsche Forschungsgemeinschaft, the Bundesministerium für Bildung und Forschung (German Neuropathic Pain Network) and the Lundbeck Foundation, Denmark. The authors would like to thank W. Jänig for helpful comments on an earlier version of this article and M. Lotze for help with the figures.

Competing interests statement

The authors declare no competing financial interests.

FURTHER INFORMATION

Flor's laboratory: http://www.zi-mannheim.de/herta_flor0. html

Access to this links box is available online.